



A Comprehensive Diagnostic Assessment of Thyroid Nodules Utilizing Scintigraphy and Telomere Lengths (T/S ratios)

Tiroid Nodüllerinin Sintigrafi ve Telomer Uzunluğu (T/S oranı) ile Kapsamlı Tanısal Değerlendirmesi

İ Fulya Koç Öztürk¹, İ Semra Usta Özdemir¹, İ Ersen Karakılıç², İ Fatma Silan³

¹Çanakkale Onsekiz Mart University Faculty of Medicine, Department of Nuclear Medicine, Çanakkale, Türkiye

²Çanakkale Onsekiz Mart University Faculty of Medicine, Department of Internal Medicine, Division of Endocrinology and Metabolism, Çanakkale, Türkiye

³Çanakkale Onsekiz Mart University Faculty of Medicine, Department of Medical Genetics, Çanakkale, Türkiye

Abstract

Objectives: This study aims to evaluate the effectiveness and role of telomere length measurements in leukocytes, plasma free cell DNA (cfDNA), and biopsy cells, along with technetium-99m (Tc-99m) methoxyisobutylisonitrile (MIBI) scintigraphy, as non-invasive methods for diagnosing malignant thyroid lesions.

Methods: Data from 128 patients, who underwent ultrasound, Tc-99m MIBI scintigraphy, and fine-needle biopsy with a preliminary diagnosis of malignant thyroid nodules, were analyzed. In 98 patients, telomere lengths in leukocytes (from blood), cfDNA (from plasma), and biopsy cells were measured using the quantitative polymerase chain reaction method, and the relative telomere/single copy gene (T/S) ratio was calculated. Based on cytological examination results, patients were categorized into three groups: malignant, benign, and suspicious. Group differences were analyzed using the Kruskal-Wallis and Chi-square tests, and correlations between variables were examined with Spearman correlation analysis.

Results: The sensitivity, specificity, positive predictive value, negative predictive value, and accuracy of Tc-99m MIBI scintigraphy for diagnosing malignant thyroid nodules were 64.70%, 79.16%, 29.72%, 83.51%, and 67.96%, respectively. While these results align with the literature, the positive predictive value was notably lower. No significant differences were observed in telomere lengths (T/S ratios) in leukocytes, plasma, or tissue between the groups.

Conclusion: Tc-99m MIBI scintigraphy demonstrates reasonable diagnostic accuracy for identifying malignancy in thyroid nodules. Contrary to limited reports, telomere length measurements may not be a reliable method for predicting thyroid malignancy. Larger studies are needed to further explore these findings.

Keywords: Thyroid cancer, technetium-99m methoxyisobutylisonitrile scintigraphy, cell DNA, liquid biopsy, circulating tumor DNA, telomere

Öz

Amaç: Bu çalışma, lökositlerde, plazma serbest hücre DNA'sında (cfDNA) ve biyopsi hücrelerinde telomer uzunluğu ölçümleri ile teknesyum-99m (Tc-99m) metoksiizobütizonitril (MIBI) sintigrafisinin, kötü huylu tiroid lezyonlarının teşhisinde non-invaziv yöntemler olarak etkinliğini ve rolünü değerlendirmeyi amaçlamaktadır.

Yöntem: Malign tiroid nodülleri ön tanısı konulan ve ultrason, Tc-99m MIBI sintigrafisi ve ince iğne biyopsisi uygulanan 128 hastanın verileri analiz edilmiştir. Doksan sekiz hastada, lökositlerde (kandan), cfDNA'da (plazmadan) ve biyopsi hücrelerinde telomer uzunlukları kantitatif polimeraz

Address for Correspondence: Semra Usta Özdemir, Çanakkale Onsekiz Mart University Faculty of Medicine, Department of Nuclear Medicine, Çanakkale, Türkiye

E-mail: drsemrausta@gmail.com **ORCID ID:** orcid.org/0000-0003-1302-9630

Received: 19.10.2024 **Accepted:** 02.02.2025 **Epub:** 26.05.2025

Cite this article as: Koç Öztürk F, Usta Özdemir S, Karakılıç E, Silan F. A Comprehensive Diagnostic Assessment of Thyroid Nodules Utilizing Scintigraphy and Telomere Lengths (T/S ratios). Mol Imaging Radionucl Ther.



Copyright© 2025 The Author. Published by Galenos Publishing House on behalf of the Turkish Society of Nuclear Medicine. This is an open access article under the Creative Commons Attribution-NonCommercial-NoDerivatives 4.0 (CC BY-NC-ND) International License.

zincir reaksiyonu yöntemiyle ölçülmüş ve göreceli telomer/tek kopya gen (T/S) oranı hesaplanmıştır. Sitolojik inceleme sonuçlarına göre hastalar; kötü huylu, iyi huylu ve şüpheli olmak üzere üç gruba ayrılmıştır. Gruplar arası farklar Kruskal-Wallis ve ki-kare testleriyle analiz edilmiş, değişkenler arasındaki korelasyonlar Spearman korelasyon analizi ile değerlendirilmiştir.

Bulgular: Tc-99m MIBI sintigrafisinin kötü huylu tiroid nodüllerini teşhis etmedeki duyarlılık, özgüllük, pozitif öngörü değeri, negatif öngörü değeri ve doğruluk oranları sırasıyla %64,70, %79,16, %29,72, %83,51 ve %67,96 olarak bulunmuştur. Bu sonuçlar literatürle uyumlu olmakla birlikte, pozitif öngörü değerinin belirgin şekilde düşük olduğu gözlemlenmiştir. Lökosit, plazma veya doku örneklerindeki telomer uzunlukları (T/S oranları) açısından gruplar arasında anlamlı bir fark bulunmamıştır.

Sonuç: Tc-99m MIBI sintigrafisi, tiroid nodüllerinde malignitenin tespitinde makul bir tanısallık doğruluk sunmaktadır. Ancak sınırlı raporlara rağmen, telomer uzunluğu ölçümlerinin tiroid malignitesini öngörmeye güvenilir bir yöntem olmayabileceği anlaşılmaktadır. Bu bulguların daha kapsamlı çalışmalarla araştırılması gerekmektedir.

Anahtar kelimeler: Tiroid kanseri, teknesyum-99m metoksi izobütilizonitril sintigrafisi, hücre DNA'sı, sıvı biyopsi, dolaşan tümör DNA'sı, telomer

Introduction

It is crucial to determine the functional status of the detected thyroid nodules and whether they are malignant. For this purpose, thyroid function tests, ultrasound (US) findings, and scintigraphic evaluations are conducted on patients (1,2).

Although thyroid function tests provide valuable information about the functional status of the thyroid gland and nodules, they do not indicate the presence of malignancy. US imaging can assess the size, echogenicity, structure, presence of micro- and macro-calcifications, margin irregularity, peripheral halo, shape, and vascularity, of nodules. Among these features, hypoechogenicity, microcalcifications, and irregular margins are the characteristics most strongly associated with malignancy (3,4,5). Additionally, thyroid US can evaluate the presence of pathological lymph nodes in the neck or signs of invasion in surrounding tissues. However, no US finding alone is sufficiently sensitive and specific for detecting malignancy (5).

Another method used to assess the malignancy potential of thyroid nodules is thyroid scintigraphy. In thyroid scintigraphy with technetium-99m (Tc-99m) methoxyisobutylisonitrile (MIBI), uptake rates and washout levels can provide insights into the presence of malignancy in nodules (6). Tc-99m MIBI is a tracer used to detect P-glycoprotein (Pgp) function and inhibition *in vivo*, which is associated with the multidrug resistance mechanism in tumors. The multidrug resistance (MDR1) Pgp affects the uptake of MIBI in tumor cells, making it a preferred agent for differentiating benign from malignant thyroid nodules (6). Studies have shown that the likelihood of malignancy increases in hypofunctioning nodules with MIBI uptake, while nodules without uptake are generally benign. In another study, 35% of nodules showing uptake with Tc-99m MIBI were found to be malignant (7).

In recent years, liquid biopsy has emerged as an important innovation in distinguishing between benign and

malignant thyroid nodules (8). Liquid biopsy enables the non-invasive detection of biological markers, such as cell-free DNA (cfDNA) released by tumors, in body fluids like blood. cfDNA can provide crucial insights into the presence of malignancies. These biomarkers reflect the genetic characteristics and mutations of the tumor, and can be used for cancer diagnosis, prognostic evaluation, monitoring treatment response, and determining those at high risk (9,10). Telomeric DNA lengths are a significant parameter in cancer biology, as changes in telomere length have been shown to be associated with tumor formation and progression. Telomeres are protective structures located at the ends of chromosomes that delay cellular aging and apoptosis. The majority of cancer cells express the enzyme telomerase, which lengthens telomeres, granting the cells immortality. In particular, the telomerase enzyme is upregulated in many malignancies, including thyroid cancer. Therefore, telomere length and telomerase activity are being explored as potential biomarkers for cancer diagnosis. The release of cfDNA into the bloodstream is related to increased cell death and tumor microcirculation associated with cancer cells. However, it has also been shown that cfDNA can increase in other conditions, such as trauma, inflammation, and myocardial infarction, so the specificity of cfDNA measurements for cancer must be interpreted with caution (11,12).

Traditional methods used to detect malignancy in thyroid nodules, such as fine-needle aspiration biopsy (FNAB), are invasive techniques. However, since these methods take samples from only specific parts of the tumor tissue, they may not fully reflect tumor heterogeneity (13,14). This can lead to ambiguous or uncertain results.

For these reasons, our study aims to investigate the diagnostic accuracy and role of non-invasive methods, including Tc-99m MIBI scintigraphy and telomere length measurements (a form of liquid biopsy), in detecting malignant thyroid lesions.

Materials and Methods

Study Population

A total of 128 patients were included in the study, who underwent Tc-99m MIBI thyroid-tumor scan scintigraphy at the Nuclear Medicine Clinic due to suspected malignancy, FNAB in the endocrinology clinic, and cfDNA and telomere length measurements in blood, plasma, and biopsy samples in the medical genetics laboratory. While all patients underwent scintigraphy and biopsy, telomere lengths were measured in 98 of them. Patients with thyroiditis and insufficient biopsy material were excluded from the study.

The groups were formed based on the Bethesda classification (I: Non-diagnostic/unsatisfactory, II: Benign (colloid and follicular cells), III: atypia of undetermined significance/follicular lesion of undetermined significance (AUS/FLUS) (follicular or lymphoid cells with atypical features), IV: Suspicious for malignancy, VI: Malignant).

Patients with a Bethesda Class I diagnosis were excluded from the study. Those with a Bethesda Class II diagnosis were categorized as the benign group. Patients in Bethesda Classes III, IV, and V were grouped into the suspicious group. Lastly, those with a Bethesda Class VI diagnosis were classified as the malignant group.

All participants were informed about the study prior to the collection of blood and biopsy samples, and they were included after obtaining signed consent forms. This study received ethical approval from the Çanakkale Onsekiz Mart University Rectorate Clinical Research Ethics Committee (date: 12/03/2020, decision no: 2020-04).

Technetium-99m Methoxyisobutylisonitrile Scintigraphy

The Tc-99m MIBI scintigraphies were obtained using a dual-head gamma camera system (Infinia, General Electric Medical Systems, Milwaukee, Wisconsin, USA) with a low-energy, parallel-hole, high-resolution collimator, a 20% window width, and a 140 KeV photopeak of Tc-99m. Early planar, 15-minute single photon emission computed tomography and 2-hour planar imaging were performed after the injection (0.31 mCi/kg sestamibi). The Tc-99m MIBI scintigraphy images were evaluated by two nuclear medicine experts. Lesions were categorized as “isoactive” if their uptake was equal to or greater than the background activity and/or thyroid tissue uptake, and “hyperactive” if the lesion’s uptake was greater than the background activity and/or thyroid tissue activity.

Measurement of Telomere Length by Quantitative Polymerase Chain Reaction Method

Preparation of Standards

In all studies, DNA obtained from a venous blood sample taken from a healthy young individual was used as a calibrator. In studies normalized with the calibrator, a standard curve is not necessary for each experiment. Since the target/reference gene ratios of the samples were normalized with the calibrator target/reference gene ratio, the results are only affected by the different polymerase chain reaction (PCR) efficiencies of the target and reference genes. To mitigate this effect, the PCR efficiency can be adjusted to 2 during analysis.

Inclusion of Samples in Telomere and Betaglobulin Polymerase Chain Reaction Analysis

Primers synthesized by HPLC were diluted to 100 pmol/μL as main stocks, and intermediate stocks of 10 pmol/μL were prepared and stored at -20 °C for PCR. The samples were subjected to PCR using telomere and beta-globin primers. The samples were analyzed using the Light Cycler 2.0 (Roche) device. The quantification process was performed on the real-time PCR (Roche Light Cycler 2.0) device. Samples were analyzed in duplicate.

Quantitative Assessment of Telomere Length

When PCR efficiency is assumed to be 100%, the telomere/single copy gene (T/S) ratio is calculated as follows:

$$T/S \text{ ratio} = [2^{-Ct(\text{telomere})} / 2^{-Ct(\text{beta globin})}] - 1 = [2^{Ct(\text{telomere}) - Ct(\text{beta globin})}] - 1 = 2^{-\Delta Ct}$$

$$\Delta Ct = [Ct(\text{telomere}) - Ct(\text{beta globin})]$$

$$\text{Relatif T/S ratio} = 2^{-(\Delta Ct_1 - \Delta Ct_2)} = 2^{-\Delta \Delta Ct}$$

$$\Delta \Delta Ct = \Delta Ct_T - \Delta Ct_{\text{calibrator}}$$

Statistical Analysis

The study data were transferred into SPSS 26.0 for electronic analysis. Data control and analyses were conducted using this program. For the presentation of descriptive statistics, percentages, means, standard deviation, median, minimum, and maximum (min.-max.) values were used. Statistical evaluations included Chi-square, Kruskal-Wallis, and Spearman correlation analyses. Receiver operating characteristic (ROC) curve analysis was performed to determine the cutoff points for the relative T/S ratio values of whole blood, plasma, and tissue in detecting malignancy, and the graphs were presented. A p-value of <0.05 was considered statistically significant.

Results

Descriptive Findings

A total of 128 patients, including 101 women (79%) and 27 men (21%) aged between 19 and 85 years (mean age 52.66 ± 13.14), were included in our study. All patients had results from Tc-99m MIBI thyroid scintigraphy and thyroid biopsies, while the telomere lengths in blood, plasma, and tissue could be measured genetically in 98 patients (Table 1).

According to the pathology results, the average age (min.-max.) and gender distribution of the cases were divided into 3 groups. No statistically significant difference was found between the groups regarding age ($p=0.544$) and gender ($p=0.083$) (Table 1).

Comparison of Ultrasonographic Features of Thyroid Nodules

When comparing the nodule diameters among these three groups, no significant difference was found ($p=0.456$) (Table 1). Our study population consisted of patients categorized into Thyroid Imaging Reporting and Data System (TIRADS) categories 3, 4, and 5 according to current guidelines indicating the need for biopsy. When the distribution of TIRADS categories in the benign, suspicious, and malignant groups was examined, it was found that the benign group had the highest proportion of TIRADS 3 (54.16%), the suspicious group had the highest

proportion of TIRADS 4 (40%), and the malignant group had the highest proportion of TIRADS 5 (70.58%), which is a clinically expected result. As the risk of malignancy increases within the TIRADS categories, the likelihood of obtaining a malignant pathological result also increases. Statistical evaluation revealed that this difference is significant ($p=0.001$, Table 1).

Among the patients evaluated as TIRADS 3-4-5 on US who were underwent biopsy, the cytological results obtained according to the Bethesda classification showed that 96 patients had benign results, 11 patients had AUS/FLUS, 3 patients had follicular neoplasia or suspicion, (including Hurtle cell type), 1 patient had suspicion of malignancy, and malignancy was reported in 17 patients (Table 2). Of the 17 cases with thyroid malignancy identified, 14 were papillary carcinoma, 2 were follicular variant papillary carcinoma, and 1 was primary thyroid lymphoma based on histopathological type.

Comparison of Technetium-99m Methoxyisobutylisonitrile Scintigraphy Results

The power and effectiveness of Tc-99m MIBI thyroid scintigraphy, performed to investigate the presence of malignancy in thyroid nodules, were statistically evaluated. The specificity of Tc-99m MIBI thyroid scintigraphy in detecting benign nodules was calculated as 79.16%, and the negative predictive value was 83.51%. The sensitivity

Table 1. The demographic and clinical characteristics of the study group patients

Clinical characteristics	Study group (n=128)			
	Benign group (n=96)	Suspicious group (n=15)	Malignant group (n=17)	p-value
Age (mean ± SD)	53.46±12.72	49.53±15.13	50.88±13.95	0.544
(Min.-max.)	(19-85)	(19-77)	(20-77)	
Gender (%)				
Female	78 (81.25)	13 (86.66)	10 (58.82)	0.083
Male	18 (18.75)	2 (13.33)	7 (41.17)	
Nodule size				
Mean (mm)	22.04±10.43	18.73±9.04	22.29±15.54	0.456
(Min.-max.)	(5.0-48.0)	(5.0-35.0)	(10.0-60.0)	
TIRADS				
3 n (%)	52 (54.16)	6 (40.0)	2 (11.76)	0.001
4 n (%)	23 (23.95)	5 (33.33)	3 (17.64)	
5 n (%)	21 (21.87)	4 (26.66)	12 (70.58)	
MIBI scan				
Isoactive n (%)	76 (83.51)	9 (9.89)	6 (6.59)	-
Hyperactive n (%)	20 (54.05)	6 (16.21)	11 (29.72)	
SD: Standard deviation. TIRADS: Thyroid Imaging Reporting and Data System. MIBI: Methoxyisobutylisonitrile				

of Tc-99m MIBI thyroid scintigraphy in detecting malignant nodules was calculated as 64.70%, and the positive predictive value was 29.72%. Additionally, the diagnostic accuracy of Tc-99m MIBI thyroid scintigraphy was found to be 67.96% (Table 3).

In the suspicious group (15 individuals), among the biopsied nodules, 6 (40%) were classified as isofunctional, and 9 (60%) were classified as hyperfunctional. Due to the inability to access subsequent biopsy results or postoperative biopsy results, the validity and reliability of scintigraphy in this group could not be calculated.

Figure 1 shows examples of true-positive, false-positive, true-negative, and false-negative patients in Tc-99m MIBI thyroid scintigraphy. The image of a primary thyroid

lymphoma case, distinct from differentiated thyroid malignancies, is shown in Figure 2, where early and late images revealed radioactivity retention in a firm, fixed nodule covering the entire thyroid. Additionally, a metastatic right supraclavicular lymph node, confirmed histopathologically and showing Tc-99m MIBI retention in both early and late images, was identified.

Comparison of Telomere Lengths in Blood, Plasma, and Tissue

There was no statistically significant difference in the relative T/S ratio values of whole blood, plasma, and tissue among the groups (Table 4). Although no statistical difference was found, it was observed that the relative T/S ratio values in whole blood for patients in the malignant group, were

Table 2. Thyroid biopsy results according to the Bethesda classification

Groups	Benign group	Suspicious group			Malignant group	Total
Biopsy results (Bethesda)	Benign	AUS FL-US	Follicular neoplasia or suspicion (including hurthle cell)	Suspicion of malignancy	Malignant	
Number	96	11	3	1	17	128
Percent	75.0	8.59	2.34	0.78	13.23	100%

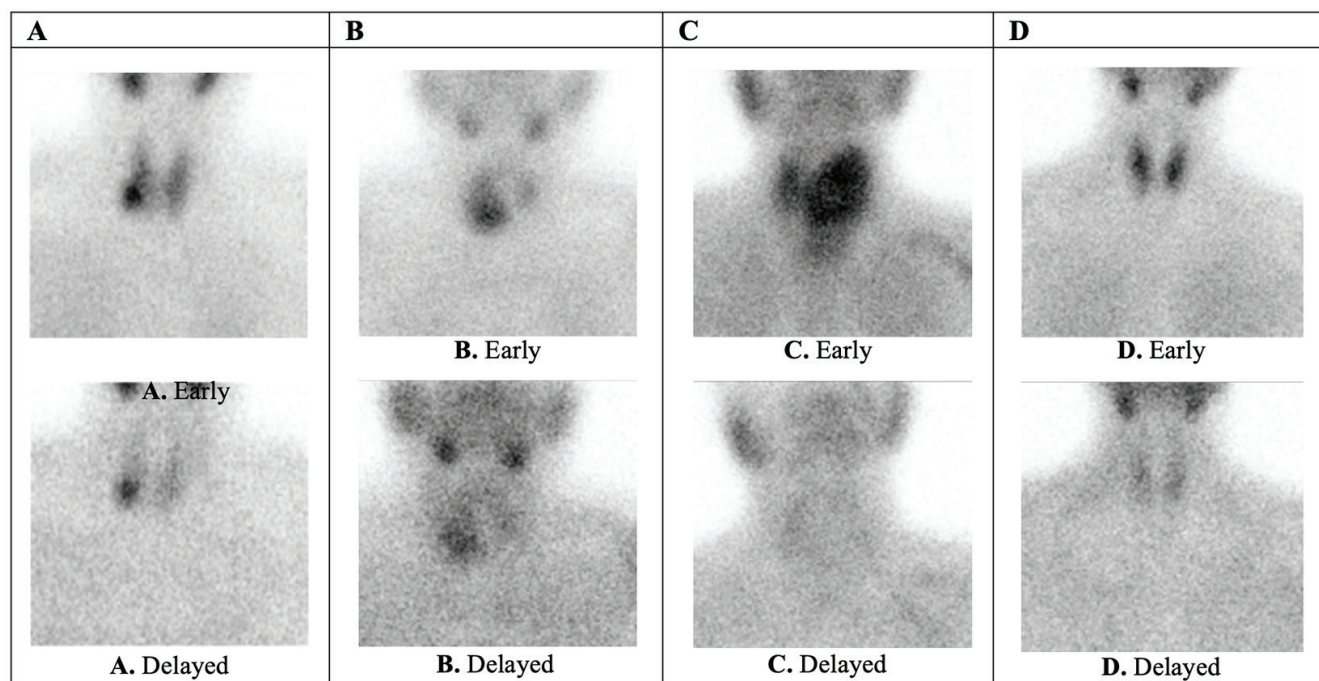

Figure 1. Tc-99m MIBI thyroid scintigraphy patient examples: A) A true positive patient example; the biopsy of the hyperactive nodule was reported as papillary thyroid carcinoma (22 mm nodule in the right lobe); B) A false positive patient example; the biopsy of the hyperactive nodule was reported as benign (35 mm nodule in the right lobe); C) A true negative patient example; the biopsy of the isoactive nodule was reported as benign (42 mm nodule in the right lobe); D) A false negative patient example; the biopsy of the isoactive nodule was reported as papillary thyroid carcinoma (17 mm nodule in the right lobe)

Tc-99m: Tc-99m: Technetium-99m, MIBI: Methoxyisobutylisonitrile

larger than those in the other groups. Conversely, for the plasma relative T/S ratio values, higher average values were obtained in the benign group compared to the suspicious and malignant groups. Additionally, the close similarity of the average tissue relative T/S ratios in the malignant and benign groups is noteworthy. When examining telomere lengths in all three groups, the order of telomere lengths was found to be “whole blood > plasma > tissue” in each group (Table 5).

On the other hand, in the ROC curve analyses, the area under the curve (AUC) for the whole blood relative T/S ratio was found to be 0.507 (Figure 3). For the plasma relative T/S ratio, AUC= 0.558 (Figure 4); and for the tissue relative T/S ratio, AUC=0.504 (Figure 5). These values indicate insufficient diagnostic accuracy (Table 6,7,8).

Discussion

Due to the limitations of existing methods for detecting thyroid cancer, research on new non-invasive approaches

is ongoing. In this study, we aimed to evaluate the role of scintigraphic imaging with Tc-99m MIBI and DNA telomere length measurement in distinguishing malignant from benign thyroid nodules.

Tc-99m MIBI scintigraphy, employed to evaluate malignancies like lung, breast, brain, lymphoma, bone, and soft tissue cancers, has also been investigated for predicting thyroid cancers. The studies reported show significant differences in diagnostic performance values, in addition to heterogeneity in inclusion criteria and methods used (15,16,17). Overall, Tc-99m MIBI scintigraphy appears to be a cost-effective method that contributes to the evaluation of thyroid nodules. However, current guidelines do not recommend the use of Tc-99m MIBI scintigraphy to predict the cancer risk of thyroid nodules (6,18,19).

In a meta-analysis by Treglia et al. (7), which included 21 studies, the pooled sensitivity and specificity of Tc-99m MIBI scintigraphy in detecting malignant thyroid nodules per lesion were 85.1% and 45.7%, respectively, regardless of previous technetium pertechnetate or iodine-123 scan results. When a limited sub-analysis was performed with data on hypofunctioning nodules from Tc-99m pertechnetate or iodine-123 scans, the pooled sensitivity and specificity were 82.1% and 62.8%, respectively. The researchers concluded that this imaging method could be helpful in patients with thyroid nodules suspected of malignancy based on conventional diagnostic techniques. They also noted that higher specificity could be achieved in hypofunctioning thyroid nodules (7,20). Based on the results of a prospective study, the researchers stated that Tc-99m MIBI scintigraphy was significantly more accurate than mutation analysis and that a negative Tc-99m MIBI scan could reliably rule out malignancy. Eighteen another study reported a strong negative relationship between Tc-

Table 3. The sensitivity, specificity, positive predictive value, and negative predictive value ratios of Tc-99m MIBI scintigraphy in detecting malignant and benign nodules

Scintigraphy findings	Pathology results		
	Benign group n (%)	Suspicious group n (%)	Malignant group n (%)
Hyperactive nodule n=37	20 (20,83)	6 (40)	11 (64,70)
Isoactive nodule n=91	76 (79,17)	9 (60)	6 (35,30)
Total n=128	96 (100)	15 (100)	17 (100)
Sensitivity: 64.70%; Specificity: 79.16%; Positive predictive value: 29.72%; Negative predictive value: 83.51%; Diagnostic accuracy: 67.96% Tc-99m: Technetium-99m, MIBI: Methoxyisobutylisonitrile			

Table 4. The comparison of cfDNA telomere length values between groups

cfDNA groups	Study group (n=98)			
	Benign group (n=77)	Suspicious group (n=7)	Malignant group (n=14)	p-value
Blood relative T/S ratio				
Mean ± SD	3.89±3.27	3.45±3.80	4.24±3.41	0.668
(Min.-max.)	(0.03-11.47)	(0.04-9.51)	(0.59-11.74)	
Plasma relative T/S ratio				
Mean ± SD	2.09±4.29	1.80±2.08	0.84±0.66	0.472
(Min-max)	(0.008-23.75)	(0.11-6.14)	(0.07-2.20)	
Tissue relative T/S ratio				
Mean ± SD	0.58±1.03	1.51±2.82	0.55±1.08	0.396
(Min.-max.)	(0.005-6.86)	(0.07-7.83)	(0.01-4.08)	
cfDNA: Cell-free DNA, T/S: Telomere/single copy gene, SD: Standard deviation				

99m MIBI uptake in thyroid lesions and MDR-associated protein-1 (21).

Although many studies have reported a high sensitivity, Tc-99m MIBI scintigraphy has low specificity and is not recommended as a first-line investigation. Instead, it is suggested as a second-line test to help reduce unnecessary surgeries (22,23).

In our study, we found the sensitivity, specificity, positive predictive value, negative predictive value, and accuracy of Tc-99m MIBI scintigraphy in distinguishing between malignant and benign thyroid nodules to be 64.7%, 79.16%, 29.72%, 83.51%, and 67.96%, respectively, in that order. Our results are generally consistent with those reported in the literature; however, the heterogeneity in patient selection and methods used in the studies make direct comparison difficult.

Table 5. The pairwise comparison of telomere lengths across all groups

n=98	Benign group (n=77)	Suspicious group (n=7)	Malignant group (n=14)
Blood-plasma relative T/S			
Z	0.380	-0.107	0.354
p-value	0.001	0.819	0.215
Plasma-tissue relative T/S			
Z	0.306	0.714	0.240
p-value	0.007	0.071	0.409
Tissue-blood relative T/S			
Z	0.026	-0.321	0.169
p-value	0.822	0.482	0.563
T/S: Telomere/single copy gene			

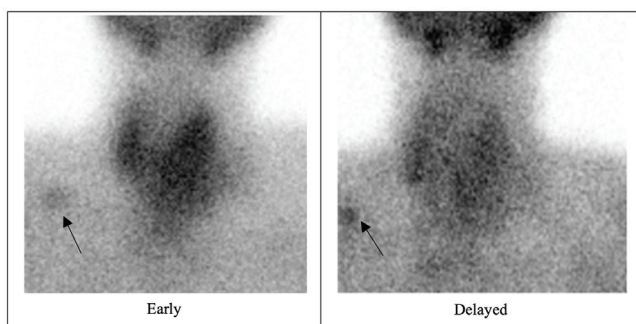

Figure 2. A Tc-99m MIBI thyroid scintigraphy example of a patient with primary thyroid lymphoma. The arrow indicates a metastatic right supraclavicular lymph node, confirmed histopathologically, showing Tc-99m MIBI retention in both early and late images
Tc-99m: Technetium-99m, MIBI: Methoxyisobutylisonitrile

One liquid biopsy method measures the telomere lengths of cells, focusing on two primary telomere repair mechanisms: telomerase activation and the alternative lengthening of telomeres (ALT), pathway, which functions independently of telomerase. While 85-95% of cancer cells express telomerase, 5-15% activate the ALT pathway (24,25). Telomerase is active in embryonic and stem cells and is upregulated in over 90% of cancers, including

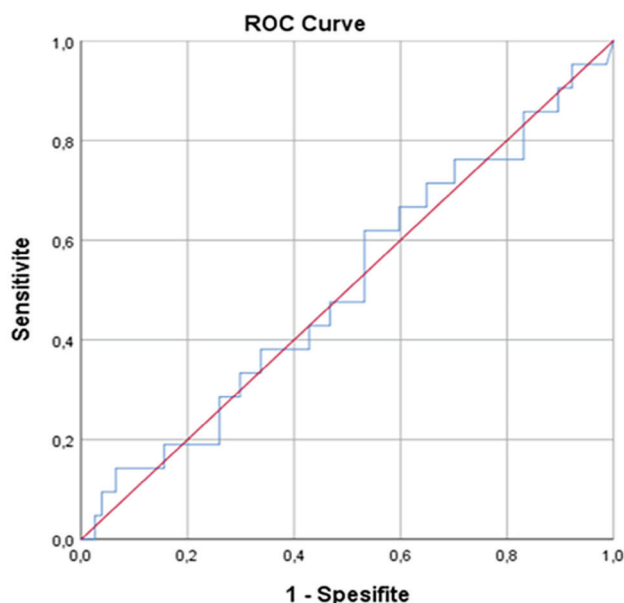

Figure 3. ROC curve analysis of blood relative T/S ratio
ROC: Receiver operating characteristic, T/S: Telomere/single copy gene

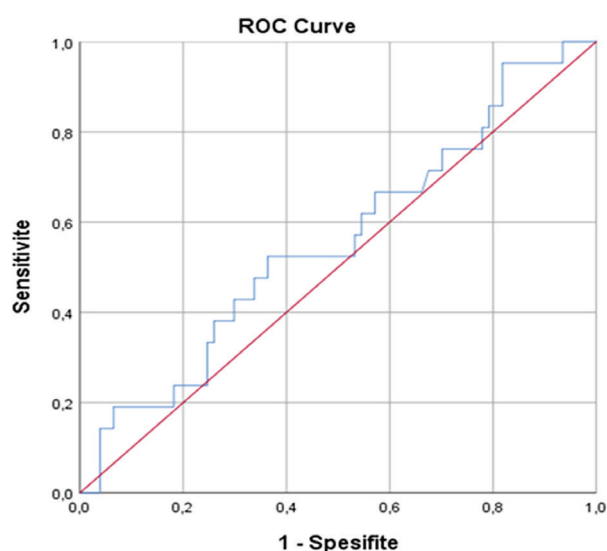

Figure 4. ROC curve analysis of plasma relative T/S ratio
ROC: Receiver operating characteristic, T/S: Telomere/single copy gene

thyroid cancer, allowing indefinite replication of cancer cells. Telomerase comprises two subunits: telomerase RNA and telomerase reverse transcriptase (TERT) (26). TERT mutations occur in 11.3% of well-differentiated papillary thyroid cancers, 17.1% of follicular thyroid cancers, 32% of widely invasive Hurthle cell carcinomas, 43.2% of poorly differentiated thyroid cancers, and 40.1% of anaplastic thyroid cancers (27).

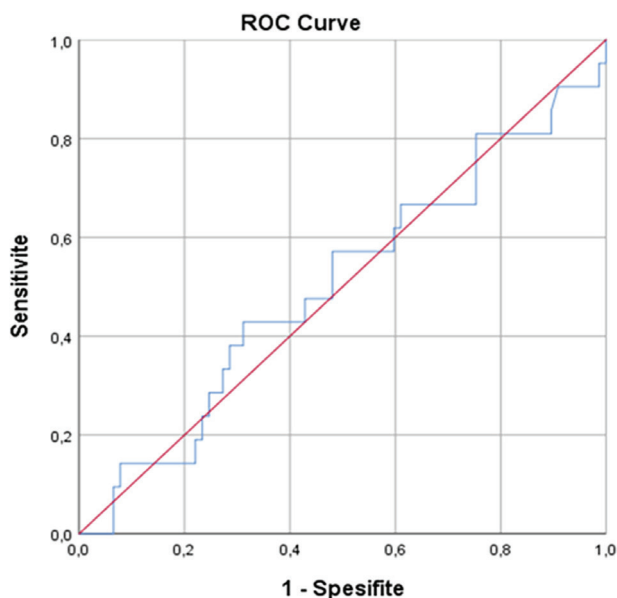

Figure 5. ROC curve analysis of thyroid biopsy tissue relative T/S ratio. ROC: Receiver operating characteristic, T/S: Telomere/single copy gene

Table 6. Blood relative T/S ratio ROC curve analysis result

Area under the curve	Standard deviation	p-value	95% confidence interval
0.507	0.072	0.924	0.365-0.648
ROC: Receiver operating characteristic, T/S: Telomere/single copy gene			

Table 7. Plasma relative T/S ratio ROC curve analysis result

Area under the curve	Standard deviation	p-value	95% confidence interval
0.558	0.071	0.416	0.418-0.698
ROC: Receiver operating characteristic, T/S: Telomere/single copy gene			

Table 8. Thyroid biopsy tissue relative T/S ratio ROC curve analysis result

Area under the curve	Standard deviation	p-value	95% confidence interval
0.504	0.074	0.959	0.359-0.648
ROC: Receiver operating characteristic, T/S: Telomere/single copy gene			

In a meta-analysis by Ma et al. (28) (which included 21 studies), shorter telomeres were found to be significantly associated with cancer risk; particularly in smoking-related cancers like bladder and lung cancers; as well as digestive and urogenital system cancers. Telomerase activity was reported to increase and telomere length was reported to decrease in thyroid cancer tissues and follicular adenomas compared to normal peritumoral tissues. In a study by Capezzone et al. (29), the average relative telomere length of familial papillary thyroid carcinoma (PTC) patients was found to be short in neoplastic thyroid tissues (0.87 ± 0.2), but no significant difference was observed compared to normal contralateral thyroid tissues (0.85 ± 0.11) and extrathyroidal tissues (0.85 ± 0.31). Conversely, in patients with sporadic PTC, the average relative telomere length was significantly shorter in neoplastic tissues (1.73 ± 0.63) than in normal contralateral tissues (2.58 ± 0.89) and extrathyroidal tissues (2.5 ± 0.86) (29). Caria et al. (30) found that the relative telomere length was significantly shorter in familial PTC samples than in sporadic PTC samples (mean 0.93 vs. 1.9). In a study comparing telomere lengths among thyroid cancer subgroups, very short telomeres were detected in 12 out of 15 PTCs (80%), 1 out of 4 follicular carcinomas (25%), all 3 Hurthle cell carcinomas (100%), and 4 out of 12 Follicular variant of papillary thyroid carcinomas (FVPTCs) (33%) when compared to adjacent normal thyroid tissue. In the same study, the average telomere lengths of thyroid tumors were statistically significant and shorter in the following order: PTC, flow cytometry/hydrocarbons, FVPTC, functional assessment/hemagglutinin, and hyperplastic nodules. Another study found that the *TINF2* gene was associated with melanoma and PTC, and in contrast to other studies, increased telomere length was observed in patients with these mutations (31).

In a prospective study measuring telomere length in leukocytes, a reduced average relative telomere length was found to be significantly associated with a higher risk of PTC (32). Another regression analysis investigating telomere length in leukocytes found that shorter relative telomere length was significantly associated with an increased risk of renal cell carcinoma (RCC), with an RTL of 3.18 ± 1.50 in the RCC group compared to 4.39 ± 1.99 in the control group (33). In a study measuring telomere length in hematological malignancies, patients had shorter average relative telomere lengths. This was observed in both familial and non-familial cases of hematological malignancies (34).

A study investigating the relationship between cfDNA levels and various biological and lifestyle factors found that acute exercise, pesticide exposure, and stress increased cfDNA. Smoking, body mass index, hypertension, circadian rhythm,

gender, age, and chronic exercise caused inconsistent changes. Ionizing radiation decreased cfDNA, while alcohol consumption and menstruation did not cause any changes (35).

In studies on cfDNA telomere lengths during cancer development, shortened telomeres in serum samples were linked to increased gastric cancer risk and early breast cancer detection. Shorter telomeres were also observed in patients with ductal carcinoma in situ (34,35). In HBV patients, longer telomeres in baseline serum were associated with HCC risk. While shortened telomeres are known to promote cancer by inducing chromosomal instability, recent studies suggest that both shortened and abnormally elongated telomeres are linked to various cancers (36).

Unlike the reported studies, our research compared telomere lengths in leukocytes, plasma cfDNA, and tumor cells, and found no statistically significant difference between relative T/S values across these groups. Although not statistically significant, the relative leukocyte T/S value was found to be higher in the malignant group compared to other groups. The relative cfDNA T/S value was higher in the benign group than in the suspicious and malignant groups. Notably, the average relative T/S ratios in tissues was very close between the malignant and benign groups.

Study Limitations

In our study, the small total number of patients and subgroup sizes limited the ability to conduct reliable statistical analyses. Therefore, further prospective, case-controlled studies with larger sample sizes and standardization of methods are needed.

Conclusion

In this study, we investigated the validity and reliability of non-invasive methods, such as Tc-99m MIBI scintigraphy and DNA telomere length measurements, in predicting the presence of malignancy in thyroid nodules. The results indicate that Tc-99m MIBI scintigraphy has a reasonable diagnostic performance in predicting the risk of malignancy in thyroid nodules. With its high negative predictive value, a negative Tc-99m MIBI scan can reliably rule out malignancy. According to our findings, the relative telomere lengths in blood (leukocytes), plasma (cfDNA), and tissue samples did not provide statistically significant results in distinguishing between malignant and benign groups. This finding is inconsistent with the limited literature suggesting that relative telomeric length may be a valid method for predicting thyroid malignancy. In the evaluation of malignancy in thyroid nodules, Tc-99m MIBI scintigraphy appears to be a more accurate and cost-effective method compared to telomere length analysis.

Ethics

Ethics Committee Approval: This study received ethical approval from the Çanakkale Onsekiz Mart University Rectorate Clinical Research Ethics Committee (date: 12/03/2020, decision no: 2020-04).

Informed Consent: All participants were informed about the study prior to the collection of blood and biopsy samples, and they were included after obtaining signed consent forms.

Acknowledgement

This study supported by Scientific Research Coordination Unit of Çanakkale Onsekiz Mart University under the project number TTU-2020-3369.

Footnotes

Authorship Contributions

Concept: S.U.Ö., Design: F.K.Ö., S.U.Ö., Data Collection or Processing: F.K.Ö., S.U.Ö., E.K., F.S., Analysis or Interpretation: F.K.Ö., S.U.Ö., E.K., F.S., Literature Search: F.K.Ö., S.U.Ö., Writing: F.K.Ö., S.U.Ö.

Conflict of Interest: No conflict of interest was declared by the authors.

Financial Disclosure: The authors declared that this study has received no financial support.

References

1. Ospina NS, Papaleontiou M. Thyroid nodule evaluation and management in older adults: A review of practical considerations for clinical endocrinologists. *Endocr Pract.* 2021;27:261-268.
2. Alexander EK, Cibas ES. Diagnosis of thyroid nodules. *Lancet Diabetes Endocrinol.* 2022;10:533-539.
3. Xia M, Song F, Zhao Y, Xie Y, Wen Y, Zhou P. Ultrasonography-based radiomics and computer-aided diagnosis in thyroid nodule management: performance comparison and clinical strategy optimization. *Front Endocrinol (Lausanne).* 2023;14:1140816.
4. Burgos N, Ospina NS, Sipos JA. The future of thyroid nodule risk stratification. *Endocrinol Metab Clin North Am.* 2022;51:305-321.
5. Hamour AF, Yang W, Lee JJW, Wu V, Ziai H, Singh P, Eskander A, Sahovaler A, Higgins K, Witterick IJ, Vescan A, Freeman J, de Almeida JR, Goldstein D, Gilbert R, Chepeha D, Irish J, Enepekides D, Monteiro E. Association of the implementation of a standardized thyroid ultrasonography reporting program with documentation of nodule characteristics. *JAMA Otolaryngol Head Neck Surg.* 2021;147:343-349.
6. Giovanella L, Campenni A, Treglia G, Verburg FA, Trimboli P, Ceriani L, Bongiovanni M. Molecular imaging with (99m)Tc-MIBI and molecular testing for mutations in differentiating benign from malignant follicular neoplasm: a prospective comparison. *Eur J Nucl Med Mol Imaging.* 2016;43:1018-1026.
7. Treglia G, Caldarella C, Saggiorato E, Ceriani L, Orlandi F, Salvatori M, Giovanella L. Diagnostic performance of (99m)Tc-MIBI scan in predicting the malignancy of thyroid nodules: a meta-analysis. *Endocrine.* 2013;44:70-78.
8. Mo H, Wang X, Ma F, Qian Z, Sun X, Yi Z, Guan X, Li L, Liu B, Xu B. Genome-wide chromosomal instability by cell-free DNA sequencing

- predicts survival in patients with metastatic breast cancer. *Breast*. 2020;53:111-118.
9. Adhit KK, Wanjari A, Menon S, K S. Liquid Biopsy: An evolving paradigm for non-invasive disease diagnosis and monitoring in medicine. *Cureus*. 2023;15:e50176.
 10. Lone SN, Nisar S, Masoodi T, Singh M, Rizwan A, Hashem S, El-Rifai W, Bedognetti D, Batra SK, Haris M, Bhat AA, Macha MA. Liquid biopsy: a step closer to transform diagnosis, prognosis and future of cancer treatments. *Mol Cancer*. 2022;21:79.
 11. Fan HC, Chang FW, Tsai JD, Lin KM, Chen CM, Lin SZ, Liu CA, Harn HJ. Telomeres and cancer. *Life (Basel)*. 2021;11:1405.
 12. Okamoto K, Seimiya H. Revisiting telomere shortening in cancer. *Cells*. 2019; 8:107.
 13. Velez Torres JM, Vaickus LJ, Kerr DA. Thyroid Fine-Needle Aspiration: The current and future landscape of cytopathology. *Surg Pathol Clin*. 2024;17:371-381.
 14. Juhlin CC, Baloch ZW. Pitfalls in Thyroid fine-needle aspiration cytopathology: an approach to atypical findings. *Acta Cytol*. 2024;68:179-193.
 15. Xu HB, Li L, Xu Q. Tc-99m sestamibi scintimammography for the diagnosis of breast cancer: meta-analysis and meta-regression. *Nucl Med Commun*. 2011;32:980-988.
 16. Nosotti M, Santambrogio L, Gasparini M, Baisi A, Bellaviti N, Rosso L. Role of (99m)Tc-hexakis-2-methoxy-isobutylisonitrile in the diagnosis and staging of lung cancer. *Chest*. 2002; 122:1361-1364.
 17. Giovanella L, Petranović Ovčariček P. Functional and molecular thyroid imaging. *Q J Nucl Med Mol Imaging*. 2022;66:86-92.
 18. Giubbini R, Bertagna F. 99mTc-MIBI imaging in thyroid nodules: is it useful? *Endocrine*. 2014; 46:1-2.
 19. Verburg FA, Behrendt FF, Mottaghy FM, Heinzel A. Cost-effectiveness of (99m)Tc-MIBI in the evaluation of thyroid nodules for malignancy: A new lease of life for an old radiopharmaceutical? *Eur J Nucl Med Mol Imaging*. 2014;41:102-104.
 20. Manevska N, Makazlieva T, Stoilovska Rizova B, Stojanoski S. The usefulness of [99mTc]MIBI scintigraphy in the diagnostic algorithm of ultrasonographical suspected thyroid nodules by using EU-TIRADS criteria. *Nucl Med Rev Cent East Eur*. 2023;26:29-33.
 21. Saggiorato E, Angusti T, Rosas R, Martinese M, Finessi M, Arecco F, Trevisiol E, Bergero N, Puligheddu B, Volante M, Podio V, Papotti M, Orlandi F. 99mTc-MIBI imaging in the presurgical characterization of thyroid follicular neoplasms: relationship to multidrug resistance protein expression. *J Nucl Med*. 2009;50:1785-1793.
 22. Campenni A, Giovanella L, Siracusa M, Alibrandi A, Pignata SA, Giovinnazzo S, Trimarchi F, Ruggeri RM, Baldari S. (99m)Tc-methoxy-isobutyl-isonitrile scintigraphy is a useful tool for assessing the risk of malignancy in thyroid nodules with indeterminate fine-needle cytology. *Thyroid*. 2016;26:1101-1109.
 23. Wale A, Miles KA, Young B, Zammit C, Williams A, Quin J, Dizdarevic S. Combined (99m)Tc-methoxyisobutylisonitrile scintigraphy and fine-needle aspiration cytology offers an accurate and potentially cost-effective investigative strategy for the assessment of solitary or dominant thyroid nodules. *Eur J Nucl Med Mol Imaging*. 2014;41:105-115.
 24. Sohn EJ, Goralsky JA, Shay JW, Min J. The molecular mechanisms and therapeutic prospects of alternative lengthening of telomeres (ALT). *Cancers (Basel)*. 2023;15:1945.
 25. Palm W, de Lange T. How shelterin protects mammalian telomeres. *Annu Rev Genet*. 2008; 42:301-334.
 26. Shay JW, Wright WE. Role of telomeres and telomerase in cancer. *Semin Cancer Biol*. 2011;21:349-353.
 27. Fumagalli M, Rossiello F, Clerici M, Barozzi S, Cittaro D, Kaplunov JM, Bucci G, Dobrev M, Matti V, Beausejour CM, Herbig U, Longhese MP, d'Adda di Fagagna F. Telomeric DNA damage is irreparable and causes persistent DNA-damage-response activation. *Nat Cell Biol*. 2012;14:355-365.
 28. Ma H, Zhou Z, Wei S, Liu Z, Pooley KA, Dunning AM, Svenson U, Roos G, Hosgood HD 3rd, Shen M, Wei Q. Shortened telomere length is associated with increased risk of cancer: a meta-analysis. *PLoS One*. 2011;6:e20466.
 29. Capezzone M, Marchisotta S, Cantara S, Pacini F. Telomeres and thyroid cancer. *Curr Genomics*. 2009;10:526-533.
 30. Caria P, Cantara S, Frau DV, Pacini F, Vanni R, Dettori T. Genetic heterogeneity of HER2 amplification and telomere shortening in papillary thyroid carcinoma. *Int J Mol Sci*. 2016;17:1759.
 31. He H, Li W, Comiskey DF, Liyanarachchi S, Nieminen TT, Wang Y, DeLap KE, Brock P, de la Chapelle A. A truncating germline mutation of TINF2 in individuals with thyroid cancer or melanoma results in longer telomeres. *Thyroid*. 2020;30:204-213.
 32. Li J, An C, Zheng H, Lei T, Zhang N, Zheng Y, Yang M. Leukocyte telomere length and risk of papillary thyroid carcinoma. *J Clin Endocrinol Metab*. 2019;104:2712-2718.
 33. Park JY, Luu HN, Park HY, Lin HY, Radlein S, Di Pietro G, Yeo CD, Kim SJ, Kang N, Antwi S, Sexton WJ, Spiess PE, Dickinson S, Parker A. Telomere length in peripheral blood leukocytes and risk of renal cell carcinoma. *Transl Cancer Res*. 2019;8(Suppl 4):S397-S403.
 34. Blackburn NB, Charlesworth JC, Marthick JR, Tegg EM, Marsden KA, Srikanth V, Blangero J, Lowenthal RM, Foote SJ, Dickinson JL. A retrospective examination of mean relative telomere length in the tasmanian familial hematological malignancies study. *Oncol Rep*. 2015;33:25-32.
 35. Medina JE, Dracopoli NC, Bach PB, Lau A, Scharpf RB, Meijer GA, Andersen CL, Velculescu VE. Cell-free DNA approaches for cancer early detection and interception. *J Immunother Cancer*. 2023;11:e006013.
 36. Wan S, Hann HW, Ye Z, Hann RS, Lai Y, Wang C, Li L, Myers RE, Li B, Xing J, Yang H. Prospective and longitudinal evaluations of telomere length of circulating DNA as a risk predictor of hepatocellular carcinoma in HBV patients. *Carcinogenesis*. 2017;38:439-446.