



¹⁸F-FDG PET/CT of a Multicentric Castleman Disease with Lymph Node and Skin Involvement

¹⁸F-FDG PET/BT'de Lenf Nodu ve Deri Tutulumları Olan Multisentrik Castleman Hastalığı

• Merve Yücel¹, • Tanık Şengöz¹, • Nilay Şen Türk²

¹Pamukkale University Faculty of Medicine, Department of Nuclear Medicine, Denizli, Türkiye

²Pamukkale University Faculty of Medicine, Department of Pathology, Denizli, Türkiye

Abstract

Herein, we describe a rare case of multicentric Castleman disease with multiple lymph node and skin involvement. Ultrasonography of a 38-year-old patient with weakness and fever revealed multiple lymphadenopathies in both inguinal regions. Diagnosed via lymph node biopsy was Castleman's disease, a plasma cell variant. He was diagnosed with prurigo nodularis, lymphocytic vasculitis, and stasis dermatitis in the biopsies of skin lesions located in different regions. ¹⁸F-fluorodeoxyglucose positron emission tomography/computed tomography showed multiple hypermetabolic lymph nodes in the axilla, abdomen, pelvis, and both popliteal areas, multiple hypermetabolic skin thickenings, and skin lesions in both arms, legs, and feet.

Keywords: ¹⁸F-FDG PET/CT, multicentric Castleman disease, skin involvement

Öz

Multipl lenf nodu ve deri tutulumu ile seyreden nadir bir multisentrik Castleman hastalığı olgusunu tanımlıyoruz. Halsizlik ve ateş yakınması olan 38 yaşındaki hastaya yapılan ultrasonografide her iki inguinal bölgede çok sayıda lenfadenopati saptandı. Lenf nodu biyopsisi ile Castleman hastalığı, plazma hücre varyantı tanısı kondu. Farklı bölgelerdeki deri lezyonlarından yapılan biyopsilerde prurigo nodularis, lenfositik vaskülit ve staz dermatit tanısı almış olup, ¹⁸F-florodeoksiglukoz pozitron emisyon tomografisi/bilgisayarlı tomografide aksilla, abdomen, pelvis ve her iki popliteal bölgede çok sayıda hipermetabolik lenf nodu, her iki kolda, her iki bacakta ve ayakta multipl hipermetabolik deri kalınlaşması ve deri lezyonları görüldü.

Anahtar kelimeler: ¹⁸F-FDG PET/BT, multisentrik Castleman hastalığı, deri tutulumu

Address for Correspondence: Merve Yücel, Asst. Pamukkale University Faculty of Medicine, Department of Nuclear Medicine, Denizli, Türkiye

E-mail: myyucel96@gmail.com **ORCID ID:** orcid.org/0009-0008-1651-6083

Received: 15.02.2024 **Accepted:** 08.08.2024 **Epub:** 26.05.2025

Cite this article as: Yücel M, Şengöz T, Şen Türk N. ¹⁸F-FDG PET/CT of a multicentric Castleman Disease with lymph node and skin involvement. Mol Imaging Radionucl Ther.



Copyright© 2025 The Author. Published by Galenos Publishing House on behalf of the Turkish Society of Nuclear Medicine. This is an open access article under the Creative Commons Attribution-NonCommercial-NoDerivatives 4.0 (CC BY-NC-ND) International License.

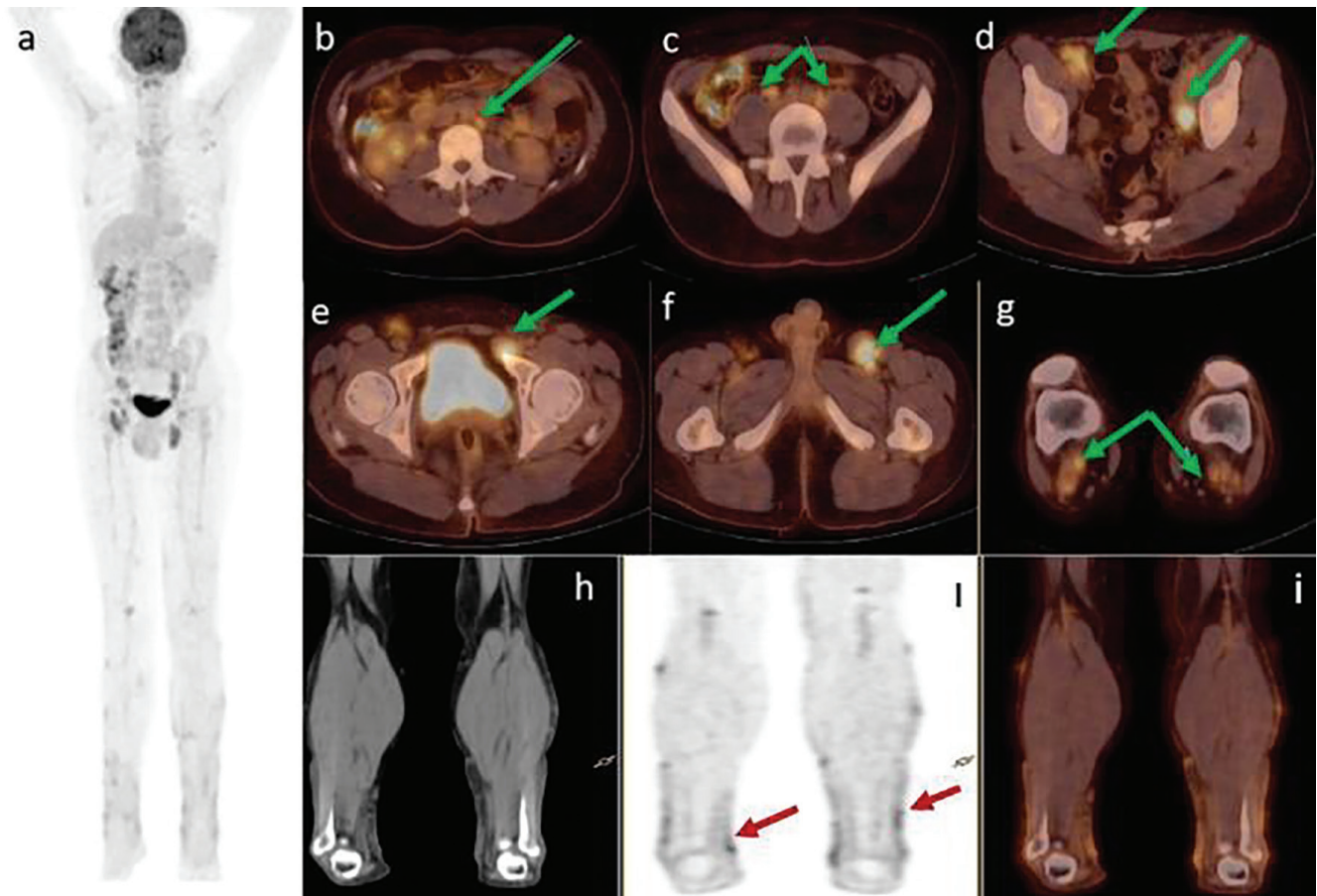

Figure 1. A 38-year-old male patient with weakness and fever. He had itchy skin lesions for 10 years and has been treated for dermatitis, but the lesions persisted despite treatment. Ultrasonography revealed multiple lymphadenopathies in both inguinal regions. In routine blood tests, C-reactive protein, white blood cells, sedimentation, urea, and blood urea nitrogen levels are high. Acute renal failure. Serum protein electrophoresis revealed hypoalbuminemia and hypergammaglobulinemia. Human herpes virus 8 (HHV8) was negative. On physical examination, extensive erythematous excoriated plaques were observed on the trunk and extremities and purplish hyperkeratotic plaques with atrophic ulcerated areas in the middle were observed. Whole-body ^{18}F -fluorodeoxyglucose positron emission tomography/computed tomography (^{18}F -FDG PET/CT) maximum intensity projection images (a) and transaxial fusion PET/CT images revealed bilateral paraaortic (b), bilateral parailiac (c) (arrowhead; SUV_{max} :3.5), bilateral external-internal iliac (d), left inguinal and femoral (e, f) (arrowhead; SUV_{max} :6,3), bilateral popliteal (g) (arrowhead; SUV_{max} :4.2) hypermetabolic lymph nodes (green arrows). Multiple hypermetabolic skin lesions are seen on transaxial CT (h), PET (i; red arrows) and fusion PET/CT images (i).

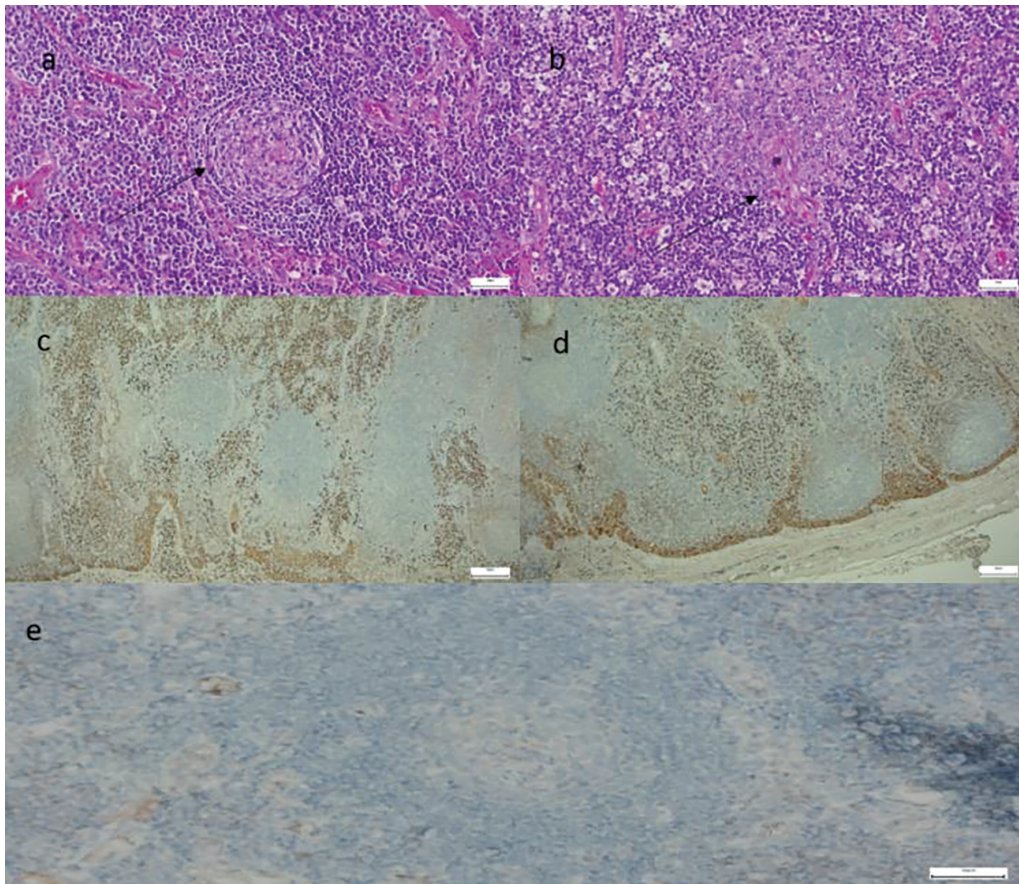

Figure 2. Biopsy of the left inguinal lymph node was performed. In microscopic examination, hyperplastic follicles were observed in the lymph nodes (a) (black arrow). In the hyperplastic follicles, the hyalinized vascular structures extended to the germinal center (b) (black arrow). Polyclonal staining was observed in plasma cells stained with kappa and lambda light chains (c, d). HHV8 was negative (e). Hodgkin and non-Hodkin lymphoma were ruled out with Castleman's disease 3 (CD) 3, CD 20, paxillin antigen expression in synovial tissue (PAXS), optical coherence tomography-2, B-cell lymphoma (Bcl)-2, Bcl-6, cyclin D1, CD4, CD8, CD30, epithelial membrane antigen, anaplastic lymphoma kinase, CD21, CD68, kappa, lambda, and Ki-67 antibodies. The pathological diagnosis was made as "CD, Plasma Cell Variant" with morphological and immunohistochemical findings. He was diagnosed with prurigo nodularis, lymphocytic vasculitis, and stasis dermatitis based on biopsies of skin lesions located in different regions. CD is a rare chronic lymphoproliferative disorder characterized by unexplained enlarged lymph nodes that was first described by Castleman et al. (1) in 1956. There are two clinical types of CD: unicentric CD and multicentric Castleman's disease (MCD). MCD is a systemic disease characterized by multiple lymph nodes, in addition to symptoms such as fever, night sweats, and weight loss (2,3). Although rare, renal involvement can complicate the disease. Nephrotic syndrome, acute renal failure, interstitial nephritis, thrombotic microangiopathy, renal lymphoma, and renal amyloidosis have been reported (4). Skin involvement is very rare in CD. In the literature, skin lesions such as paraneoplastic pemphigus, lichenoid-nodular and maculopapular eruptions, Kaposi's sarcoma, polyneuropathy, organomegaly, endocrinopathy, monoclonal gammopathy, skin changes syndrome, autoimmune bleeding disorders, cutaneous necrotizing vasculitis, and xanthogranuloma have been reported (5). A few case reports and one original article were found regarding the use of ^{18}F -FDG-PET/CT in CD (5,6,7). In the study of Lee et al. (7), 4 of 12 patients with CD were unicentric, whereas 8 were multicentric. All lesions had moderate to high ^{18}F -FDG uptake. There are no studies in the literature on ^{18}F -FDG PET/CT in patients with MCD and skin lesions. Our case was clinically considered to be one of the skin diseases seen in CD patients. ^{18}F -FDG draws attention as a case of acute renal failure with skin and multiple lymph node involvement on PET/CT. Studies on ^{18}F -FDG PET/CT in MCD patients have been published. In a study by Jiang et al. (8), multiple lymphadenopathies as well as thickened skin with increased activity in the hip area were observed in a patient on ^{18}F -FDG PET/CT images (SUV_{max} : 10.9). Skin biopsy revealed infection.

Ethics

Informed Consent: Patient consent was obtained.

Footnotes

Authorship Contributions

Surgical and Medical Practices: M.Y., T.Ş., Concept: T.Ş., Design: M.Y., T.Ş., N.Ş.T., Data Collection or Processing: N.Ş.T., Analysis or Interpretation: T.Ş., Literature Search: M.Y., Writing: M.Y.

Conflict of Interest: No conflicts of interest were declared by the authors.

Financial Disclosure: The authors declare that this study has received no financial support.

References

1. Castleman B, Iverson L, Menendez VP. Localized mediastinal lymphnode hyperplasia resembling thymoma. *Cancer*. 1956;9:822-830.
2. Cervantes CE, Correa R. Castleman disease: a rare condition with endocrine manifestations. *Cureus*. 2015;7:e380.
3. Kessler E. Multicentric giant lymph node hyperplasia. A report of seven cases. *Cancer*. 1985;56:2446-2451.
4. Uthup S, Balachandran K, Ammal VA, Abdul Salam R, George J, Nair GM, Leela M. Renal involvement in multicentric Castleman disease with glomeruloid hemangioma of skin and plasmacytoma. *Am J Kidney Dis*. 2006;48:e17-24.
5. Kim HJ, Han JH, Bang CH, Park KS, Cho SG, Yoo DS, Kim KM, Park HJ, Park YM, Lee JY, Lee JH. Cutaneous disorders associated with Castleman's disease. *Acta Derm Venereol*. 2019;99:984-989.
6. Hwang JP, Kim J, Park JM. Human immunodeficiency virus negative multicentric Castleman's disease coexistent with Kaposi's sarcoma on 18F FDG PET/CT: A case report. *Mol Clin Oncol* 2019;10:318-320.
7. Lee ES, Paeng JC, Park CM. Metabolic characteristics of castleman disease on 18F-FDG PET in relation to clinical Implication. *Clin Nucl Med* 2013;38:339-342.
8. Jiang Y, Hou G, Zhu Z, Huo L, Li F, Cheng W. 18F-FDG PET/CT imaging features of patients with multicentric Castleman disease. *Nucl Med Commun*. 2021;42:833-838.