

Giant Abdominal Aortic Aneurysm in Bone Scan

Kemik Sintigrafisinde Dev Abdominal Aort Anevrizması

Derya Çayır¹, Mehmet Bozkurt¹, ÖÖzdeş Emer², Salih Sinan Gültekin¹, Alper Özgür Karacalıoğlu²

¹University of Health Sciences, Dışkapı Yıldırım Beyazıt Training and Research Hospital, Clinic of Nuclear Medicine, Ankara, Turkey ²University of Health Sciences, Gülhane Training and Research Hospital, Clinic of Nuclear Medicine, Ankara, Turkey

Abstract

Abdominal aortic aneurysm (AAA) may be incidentally detected in three-phased bone scintigraphy. AAA should be diagnosed prior to the development of symptoms to perform elective repair surgery. We present a rare case who presented with back pain and underwent a 3-phase bone scan with Tc-99m methylene diphosphonate, which revealed a giant AAA on blood-flow and blood-pool phases in addition to bone metastases. F-18-fluorodeoxyglucose positron emission tomography/computed tomography (CT) identified hypermetabolic liver, lung, and bone lesions, and CT component of the study confirmed the diagnosis of AAA with a maximum diameter of 92 mm. The initial two phases of a 3-phase bone scintigraphy are decisive to identify vascular pathologies that may be life-threatening, if left untreated.

Keywords: Whole body scan, Tc-99m methylene diphosphonate, abdominal aortic aneurysm, metastases, PET/CT

Öz

Abdominal aort anevrizması (AAA), 3-fazlı kemik sintigrafisinde insidental olarak saptanabilmektedir. Semptomlar ortaya çıkmadan elektif cerrahi uygulanabilmesi için, AAA tanısının doğru olarak konulması önemlidir. Burada, sırt ağrısı şikayeti ile başvuran bir olguda, Tc-99m metilen difosfonat 3-fazlı kemik sintigrafisinde kemik metastazlarının yanı sıra kan akımı ve kan havuzu fazlarında dev AAA saptanan nadir bir olgu sunuyoruz. F-18 florodeoksiglukoz pozitron emisyon tomografi/bilgisayarlı tomografide (BT) hipermetabolik karaciğer, akciğer ve kemik lezyonları görüldü ve çalışmanın BT bileşeninde maksimum çapı 92 mm olan AAA tanısı doğrulandı. 3-fazlı kemik sintigrafisinde, tedavi edilmediği takdirde yaşamı tehdit edebilecek vasküler patolojileri tanımlamak için ilk iki faz belirleyicidir.

Anahtar kelimeler: Tüm vücut kemik sintigrafisi, Tc-99m metilen difosfonat, abdominal aort anevrizması, metastaz, PET/BT

Address for Correspondence: Derya Çayır MD, University of Health Sciences, Dışkapı Yıldırım Beyazıt Training and Research Hospital, Clinic of Nuclear Medicine, Ankara, Turkey Phone: +90 535 568 10 66 E-mail: drderyaors@hotmail.com ORCID ID: orcid.org/0000-0002-7756-3210 Received: 22.06.2018 Accepted: 08.08.2018

> ©Copyright 2019 by Turkish Society of Nuclear Medicine Molecular Imaging and Radionuclide Therapy published by Galenos Yayınevi.

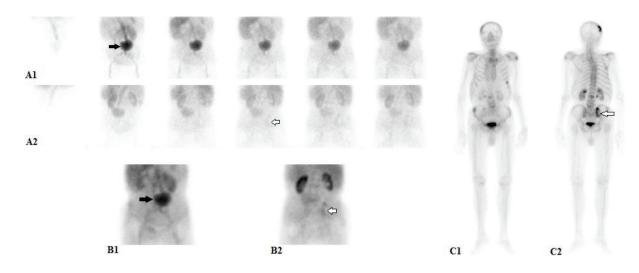

Figure 1. An 84-year-old man presented with low back pain since two months. Lumbar magnetic resonance imaging revealed hypointense lesions in the vertebral column on T1- and T2-weighted images. The patient was referred to 3-phase bone scan for evaluation of suspected bone metastasis of unknown origin. Dynamic blood-flow and static blood-pool images were obtained following intravenous bolus injection of 740 MBq (20 mCi) Tc-99m methylene diphosphonate. Blood-flow and blood-pool phase images demonstrated tracer accumulation in the left side of the mid-abdominal portion of the infrarenal area (blood-flow phase, anterior: A1; posterior: A2, black arrows), and tracer activity consistent with hyperemia in the right sacroiliac joint (blood-pool phase, anterior: B1; posterior: B2, white arrows). Late phase images showed abnormal tracer uptakes in the right parietal bone of the skull, right scapular spine, anterior side of the left 6th costa, posterior aspect of the left 12th costa, L2 and L5 vertebrae, as well as the right sacroiliac joint (late phase, anterior: C1; posterior: C2, white arrow)

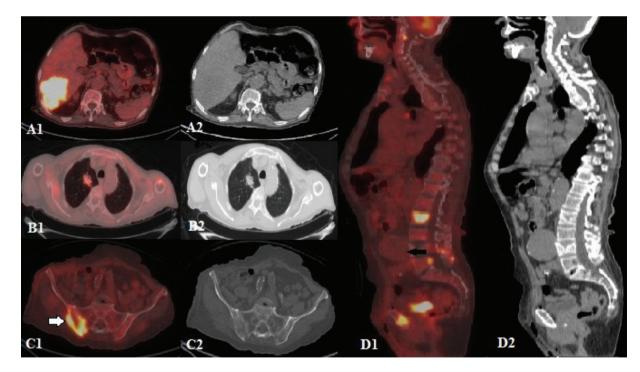

Figure 2. An F-18-fluorodeoxyglucose positron emission tomography/computed tomography was performed to identify the primary tumor site and revealed a mass lesion (86x74x120 mm) in the right lobe of the liver (SUV_{max}: 21.2) (A1, A2), an irregularly contoured right lung upper lobe anterior segment mass (27x35 mm, SUV_{max}: 4.6) (B1, B2), right hilar and subcarinal lymph nodes, and bone lesions in right iliac crest (SUV_{max}: 14.5) (C1, C2, white arrow) which were hypermetabolic, along with a hypometabolic giant abdominal aortic aneurysm (AAA) (65x92x79 mm) (D1, D2, black arrow). The patient did not have a history of trauma or infection, therefore the lesion was diagnosed as a true aneurysm. The patient was referred to cardiovascular surgery for surgical intervention and interventional radiology for liver biopsy

AAA is dilation of the abdominal aorta greater than 50% of the normal aortic diameter (1). For most adults, an infrarenal aorta with a maximum diameter of \geq 3.0 cm is considered an aneurysm (1,2,3). AAA is more likely found among men, and only 1-2% of male patients are older than 50 years (4,5). More than 90% of patients with AAA are current or past smokers, and smoking is more closely associated with AAA than atherosclerotic diseases (6). AAA should be identified accurately prior to development of symptoms and elective repair is the mainstay of treatment to prevent rupture and sudden death, especially for patients who have AAA with a maximum diameter >5.5 cm, a saccular aneurysm, or an abdominal or back pain that can be attributable to AAA. Immediate repair is recommended for patients who present with a ruptured aneurysm (1).

In three-phase bone scans, vascular pathologies (AAA, iliofemoral occlusive arterial abnormalities, and lower extremity varicose veins) that could not be detected in conventional bone scintigraphy, may be detected incidentally in blood-flow and blood-pool phases, depending on lesion vascularity (7). False AAAs in three-phase bone scan has been reported previously (8,9). However, to the best of our knowledge, our case is the first reported true AAA that was shown in a three-phase bone scan.

Ethics

Informed Consent: Consent form was filled out by all participants.

Peer-review: Externally peer-reviewed.

Authorship Contributions

Surgical and Medical Practices: D.Ç., M.B., Concept: D.Ç., Design: D.Ç., M.B., Data Collection or Processing: D.Ç., Ö.E., Analysis or Interpretation: D.Ç., Ö.E., A.Ö.K., Literature Search: D.Ç., M.B., S.S.G., Writing: D.Ç., M.B.

Conflict of Interest: No conflict of interest was declared by the authors.

Financial Disclosure: The authors declared that this study received no financial support.

References

- Johnston KW, Rutherford RB, Tilson MD, Shah DM, Hollier L, Stanley JC. Suggested standards for reporting on arterial aneurysms. Subcommittee on Reporting Standards for Arterial Aneurysms, Ad Hoc Committee on Reporting Standards, Society for Vascular Surgery and North American Chapter, International Society for Cardiovascular Surgery. J Vasc Surg 1991;13:452-458.
- 2. Hirsch AT, Haskal ZJ, Hertzer NR, Bakal CW, Creager MA, Halperin JL, Hiratzka LF, Murphy WR, Olin JW, Puschett JB, Rosenfield KA, Sacks D, Stanley JC, Taylor LM Jr, White CJ, White J, White RA, Antman EM, Smith SC Jr, Adams CD, Anderson JL, Faxon DP, Fuster V, Gibbons RJ, Hunt SA, Jacobs AK, Nishimura R, Ornato JP, Page RL, Riegel B; American Association for Vascular Surgery; Society for Vascular Surgery; Society for Cardiovascular Angiography and Interventions; Society for Vascular Medicine and Biology; Society of Interventional Radiology; ACC/AHA Task Force on Practice Guidelines Writing Committee to Develop Guidelines

for the Management of Patients With Peripheral Arterial Disease; American Association of Cardiovascular and Pulmonary Rehabilitation; National Heart, Lung, and Blood Institute; Society for Vascular Nursing; TransAtlantic Inter-Society Consensus; Vascular Disease Foundation. ACC/AHA 2005 Practice Guidelines for the management of patients with peripheral arterial disease (lower extremity, renal, mesenteric, and abdominal aortic): a collaborative report from the American Association for Vascular Surgery/Society for Vascular Surgery, Society for Cardiovascular Angiography and Interventions, Society for Vascular Medicine and Biology, Society of Interventional Radiology, and the ACC/ AHA Task Force on Practice Guidelines (Writing Committee to Develop Guidelines for the Management of Patients With Peripheral Arterial Disease): endorsed by the American Association of Cardiovascular and Pulmonary Rehabilitation; National Heart, Lung, and Blood Institute; Society for Vascular Nursing; TransAtlantic Inter-Society Consensus; and Vascular Disease Foundation. Circulation 2006;113:463-654.

- Chaikof EL, Brewster DC, Dalman RL, Makaroun MS, Illig KA, Sicard GA, Timaran CH, Upchurch GR Jr, Veith FJ; Society for Vascular Surgery. The care of patients with an abdominal aortic aneurysm: the Society for Vascular Surgery practice guidelines. J Vasc Surg 2009;50(4 Suppl):2-49.
- Ailawadi G, Eliason J, Upchurch Gr Jr. Current concepts in the pathogenesis of abdominal aortic aneurysm. J Vasc Surg 2003;38:584-588.
- Johnston KW. Influence of sex on the results of abdominal aortic aneurysm repair. Canadian Society for Vascular Surgery Aneurysm Study Group. J Vasc Surg 1994;20:914-923.
- 6. Baxter BT, Terrin MC, Dalman RL. Medical management of small abdominal aortic aneurysms. Circulation 2008;117:1883-1889.
- 7. Yang DC, Ratani RS, Mittal PK, Chua RS, Pate SM. Radionuclide threephase whole-body bone imaging. Clin Nucl Med 2002;27:419-426.
- Carson BJ, McEwan AJ, Hoskinson ME, Maguire CG. Detection of an abdominal mycotic aneurysm on three-phase bone scan. A case report. Clin Nucl Med 1995;20:267-269.
- Hsu CC, Huang YF, Chuang YW. Detection of an infected abdominal aortic aneurysm with three-phase bone scan and gallium-67 scan. Clin Nucl Med 2008;33:305-307.